MINIREVIEW

End-Organ Damage in Hypertensive Transgenic Ren-2 Rats: Influence of Early and Late Endothelin Receptor Blockade

Z. VERNEROVÁ 1,2 , P. KUJAL 1,2 , H. J. KRAMER 3 , A. BÄCKER 3 , L. ČERVENKA 1,4,5 , I. VANĚČKOVÁ 1,5

¹Center for Experimental Medicine, Institute for Clinical and Experimental Medicine, Prague, ²Department of Pathology, Third Faculty of Medicine, Charles University, Prague, Czech Republic,

Received July 7, 2008 Accepted September 24, 2008

Summary

The rat strain transgenic for the murine Ren-2 renin gene (TGR) is defined as a monogenic model of angiotensin II-dependent hypertension with endogenous activation of the renin-angiotensin system. Homozygous males TGR develop malignant hypertension with a strong salt-sensitive component. These animals show hypertension, proteinuria and high mortality. Morphological changes of renal parenchyma correspond to chronic ischemic glomerular changes. Heterozygous TGR develop only mild hypertension and thus provide a more suitable model of hypertension regarding to clinical studies. Within the renal parenchyma, secondary focal segmental glomerulosclerosis (FSGS) predominates. High-salt diet in heterozygous animals induces transition from benign to malignant phase of hypertension. In this case, ischemic glomerular changes are superimposed on preexisting secondary FSGS. In the regression model of hypertension (late-onset treatment) the effect of salt intake is attenuated. In homozygous TGR, early selective ETA receptor blockade decreased blood pressure and ameliorated end-organ damage. Late selective ET_A receptor blockade reduced podocyte injury despite final severe hypertension. Survival rate was markedly improved in both regimens with ET_A selective blockade, while there was only partial improvement with early non-selective blockade. Both bosentan and atrasentan decreased ET-1 levels in both regimens. In heterozygous TGR, early and late ET_A treatment substantially while ET_A/ET_B treatment partially improved survival rate. Significant effect on BP was found with early and late ETA blockade, while ETA/ETB blockade had no

effect. Bosentan and atrasentan similarly decreased ET-1 levels on both regimens. In conclusion, selective ET_A receptor blockade is superior to nonselective ET_A/ET_B receptor blockade in attenuating hypertension and end-organ damage. Its effect is more pronounced when applied early in the life.

Key words

Endothelin receptors • Hypertension • Morphology • Podocytes • Ren-2 rats

Corresponding author

I. Vaněčková, Center for Experimental Medicine, Institute for Clinical and Experimental Medicine, Vídeňská 1958/9, CZ-140 21, Prague 4, Czech Republic. Fax: +420241721666. E-mail: ivvn@medicon.cz

Introduction

Although the treatment of hypertension has significantly advanced in the recent decades, chronic elevation of blood pressure still results in progressive renal damage as evidenced by escalating incidence of end-stage renal disease (ESRD). Hypertension as a disease category is the second leading cause of ESRD following diabetes.

The transgenic rat strain TGR(mRen2)27 (TGR) is the first successful transgenic hypertensive rat model, in

³Section of Nephrology, Medical Policlinic, University of Bonn, Germany, ⁴Department of Physiology, Second Medical Faculty, Charles University, Prague, ⁵Center for Cardiovascular Research, Prague, Czech Republic

S70 Vernerová et al. Vol. 58

which the development of hypertension is a result of insertion of a single gene, namely the mouse Ren-2 renin gene into the rat genome (Mullins *et al.* 1990). Thus, TGR represents a well defined monogenic model of angiotensin II-dependent hypertension with endogenous activation of the renin-angiotensin system (RAS) (Jacinto *et al.* 1999).

Endothelin (ET) is known to be one of the most powerful vasoconstrictors (Yanagisawa *et al.* 1988). The action of ET is mediated by the activation of two G-protein-coupled receptor subtypes ET_A and ET_B. ET_A receptors localized on vascular smooth muscle cells cause vasoconstriction, while ET_B receptors on endothelial cells exert largely vasodilatation. Numerous studies have shown that ET system plays an important role in the pathogenesis of high blood pressure and associated end-organ damage in salt-sensitive models of hypertension (Roux *et al.* 1999). Animal models of angiotensin-dependent hypertension demonstrate further elevation in arterial blood pressure and increased risk for end-organ damage when fed a high-salt diet (Callahan *et al.* 1996, Floege *et al.* 1992).

The primary morphological lesions in hypertension are vascular, so that glomerular damage is the major pathological event leading insufficiency. Hypertension causes mesangial cell growth and glomerulosclerosis. A variety of mechanisms have been suggested to explain glomerulosclerosis. Exuberant mesangial and/or interstitial cell proliferation with subsequent matrix deposition has been proposed as a central mechanisms by a number of researchers (Floege et al. 1992, Kashgarian and Sterzel 1992). Later, podocyte injury and loss were established as crucial mechanism in the development of focal segmental sclerosis (FSGS), either primary or secondary (Pavenstädt et al. 2002). Adhesion of podocytes to Bowman's capsule critically associated with podocyte damage. Characteristic changes of filtration barrier and podocytes are best evaluated at the ultrastructural level using transmission electron microscopy histochemically using various podocyte markers.

The purpose of this review was to compare the efficacy of selective versus nonselective endothelin receptor blockade applied at various ages in the homozygous or heterozygous lines of Ren-2 TGR from the morphological point of view.

Rat models

Rats from all hypertensive models exhibit cardiac hypertrophy and demonstrate impaired

endothelium-dependent relaxation of isolated arteries (Pinto *et al.* 1998). However, more severe forms of endorgan damage such as heart failure, stroke and kidney failure, occur only in subset of them. Rat hypertensive models can be divided into a low renin form, with salt and water retention (DOCA-salt rats (Gomez-Sanchez *et al.* 1996), Dahl salt-sensitive rats (Meneely and Ball 1958), Lyon hypertensive rats (Lantelme *et al.* 1997), Milan hypertensive rat (Ferrari *et al.* 1987) and high renin form (SHR (Okamoto 1963), two-kidney one-clip model (Koletsky *et al.* 1971), TGR (Mullins *et al.* 1990) which is amenable to RAS inhibition but responds poorly to salt and water restriction.

All strains mentioned above displayed the same morphological changes leading to glomerulosclerosis. Only the degree of morphological changes is markedly different between them. Glomerulosclerosis produced closely resembles the lesions of FSGS. Acute ischemic changes of glomeruli are only sporadically present in models with accelerated hypertension (homozygous TGR) and models with salt-sensitive component on high salt diet (heterozygous TGR, DOCA). It should be mentioned out that morphological descriptions of renal parenchyma is mostly restricted to glomerulosclerosis.

Homozygous TGR

Homozygous male TGR is generally accepted as an animal model of malignant hypertension (Mullins et al. 1990, Langheinrich et al. 1996). The affected rats have highly elevated blood pressure, typical renal morphological changes and die at 50-90 days of age. (accelerated) hypertension accompanied by organ damage including kidney and heart. Hematuria is present in part of animals, significant proteinuria and high serum creatinine levels are also found (Whitworth et al. 1995, Dvořák et al. 2004). General morphological glomerular changes may be acute or chronic. Acute changes are focal, while majority of glomeruli look unchanged. The most characteristic change is fibrinoid necrosis of capillary loops, usually segmental, accompanied often by mesangiolysis and followed by crescent formation. Glomeruli with thickening of capillary walls due to duplication of basement glomerular membrane (GBM) and occasionally subendothelial widening are seen. Uninvolved glomeruli show marked congestion and dilatation of the capillary lumina. Chronic glomerular changes are of two types. The classical lesions are ischemic with shrinkage of the glomerular tuft, narrowing of the capillaries with wrinkling of their walls and collapse with filling of Bowman's space with collagen, or with subendotelial widening of GBM accompanied by collagenization of Bowman's space. Glomerular changes in homozygous male TGR mostly correspond to the above described chronic ischemic changes represented by shrinkage of the tuft and collapse (Fig. 1A). Acute changes with fibrinoid necrosis and crescent formation were seen only sporadically. A part of glomeruli showed segmental sclerosis and represented probably benign hypertension occurring before the onset of malignant phase (Dvořák et al. 2004, Vaněčková et al. 2005, Opočenský et al. 2006).

Ultrastructural studies of acute glomerular changes demonstrate dense amorphous material in the

area of fibrinoid necrosis. The mesangium may be intact or show areas of loosening of the matrix, sometimes with finely granular material. The loss of attachment of the GBM to the matrix denudes areas of mesangiolysis. Endothelial cells may be swollen, in more severely affected areas they may be necrotic. The widened subendothelial space contains floculent material of variable density. The glomeruli with long-term changes show wrinkling of the GMB which becomes both thicker and denser. In the resting glomeruli podocyte changes dominate. Regressive changes of podocytes characterized by microvillous transformation, fusion of their foot processes and vacuolization of cytoplasm with numerous resorption droplets (Fig. 1B) (Opočenský et al. 2006). Injured podocytes detach from the basement membrane and die.

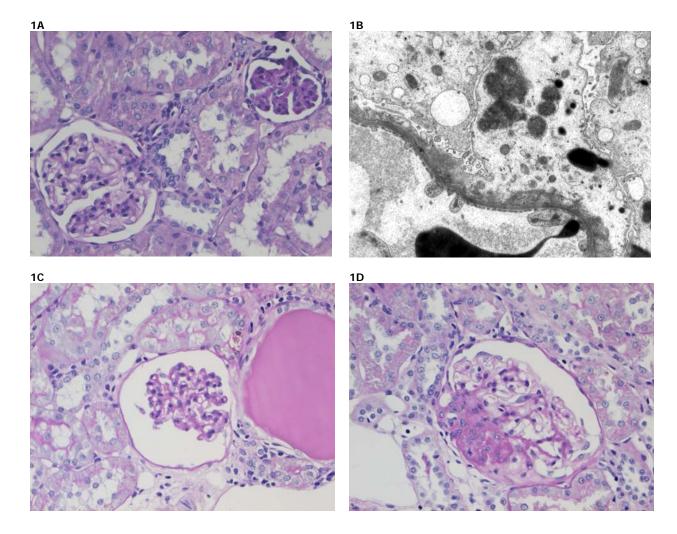

Fig. 1. A. Glomerulus with wrinkling of glomerular basement membrane, upper right (PAS, x 400). B. Electron micrograph showing regressive changes of podocytes. Podocytes with foot process effacement and a lot of droplets within the cytoplasm. (x 7 100). C. Glomerulus with collapsing capillary loops and wrinkling of the glomerular basement membrane (PAS, x 400). D. Glomerulus with focal segmental sclerosis of capillary loops. (PAS, x 400).

S72 Vernerová et al. Vol. 58

Tubulointerstitial changes vary with the severity of renal involvement. Early in the course, cellular changes range from minimal alterations to severe cell swelling or to individual cell necrosis. Only in sudden onsets of accelerated hypertension patchy necrosis of tubules may be seen. The tubules are sometimes separated by markedly edematous interstitium. The tubules in either benign or malignant hypertension share the same morphological changes, they may be atrophic and sometimes contain hyaline casts. Majority of tubules is not affected. The interstitium is widened in areas with atrophic tubules. Moderate chronic inflammatory cells are dispersed in the areas of scaring. Often, there is the transdifferentiation of tubular cells, which may express vimentin or other mesenchymal markers (Vernerová et al. also some 2008). There is evidence transdifferentiated tubular cells may contribute fibrogenesis in later stages (Strutz et al. 1994, Vongwiwatana et al. 2005). The smaller of the interlobular arteries may also show fibrinoid necrosis, which is usually a segmental change, and onion skin lesions.

Heterozygous TGR

Heterozygous male TGR provide a suitable model of hypertension, since in contrast to homozygous animals, which develop severe malignant hypertension, their hypertension is milder, thus allowing long-term studies. Such experiments are much closer to a clinical situation. Heterozygotes showed target organ damage in hearts and kidneys but no other (functional or morphological) characteristics of accelerated hypertension were found (Opočenský et al. 2004). Blood pressure, proteinuria, serum creatinine level and cardiac hypertrophy were only moderately increased. The earliest morphological hypertensive changes are ischemic, represented by two distinct glomerular lesions, a classical one with a collapse of capillary loops and GBM wrinkling (Fig. 1C), or a more recently recognized type – focal segmental glomerulosclerosis, often associated with hyalinosis (Fig. 1D). The glomeruli are slightly enlarged, but with progression of the disease there is an augmentation of the mesangial matrix and the process of sclerosis typically begins adjacent to the hilus with adhesion between the capillaries and Bowman's capsule. The sclerosis, which starts as focal one, finally involves the whole glomerulus. The same morphological picture was seen in our studies where FSGS predominated

(Vaněčková et al. 2006, Vernerová et al. 2008).

Tubulointerstitial changes did not differ from morphological changes in homozygous animals, but tubular atrophy is milder and ischemic tubular necrosis is not present. Vascular changes differ with the size of the vessel involved and also differ among individual animals. Arcuate and larger arteries show the alteration typical for atherosclerosis manifested by fibrous intimal thickening that results in the reduction of the vessel lumen. The internal elastic membrane may show splitting. Elastic reduplication is particularly prominent in the cases with a prolonged period of benign hypertension before the onset of malignant one.

High-salt diet (HSD) augmented blood pressure and allowed the onset of the malignant phase of hypertension in heterozygous male TGR (Dvořák et al. 2004). The cause of the switch from benign to malignant hypertension is not yet fully understood. Many authors have suggested that RAS is important for this, namely that inappropriate RAS activation contribute hypertension. HSD increases mortality, proteinuria, serum creatinine level and deteriorates cardiac and renal injury. Morphological picture of the renal tissue corresponds to accelerated hypertension with preceding period of benign hypertension characterized by secondary FSGS. Chronic ischemic changes in accelerated phase are augmented and the number of glomeruli with advanced sclerosis is increased (Vaněčková et al. 2006). Acute changes were not present. Tubular changes also progressed.

ET blockade in homozygous TGR

Prevention study (Fig. 2, left panel) ("early treatment" started at the age of 29 days, ended at the age of 90 days) in homozygous male Ren-2 transgenic rats fed a high-salt diet has demonstrated that the pharmacological blockade either with non-selective ET_A/ET_B or with selective ET_A receptor improved mortality (52 % in untreated, 21 % in bosentan-treated and 8 % in atrasentan-treated TGR) (Fig. 2A) and renal and left ventricular structure. However, only ET_A receptor blockade had antihypertensive effects (systolic BP 236 mmHg in untreated, 228 mmHg in bosentan-treated and 190 mmHg in atrasentan-treated TGR) (Fig. 2B). Both nonselective and selective ET_A/ET_B receptor blockers substantially reduced ET levels in the left ventricle (Fig. 2C) (Vaněčková *et al.* 2005).

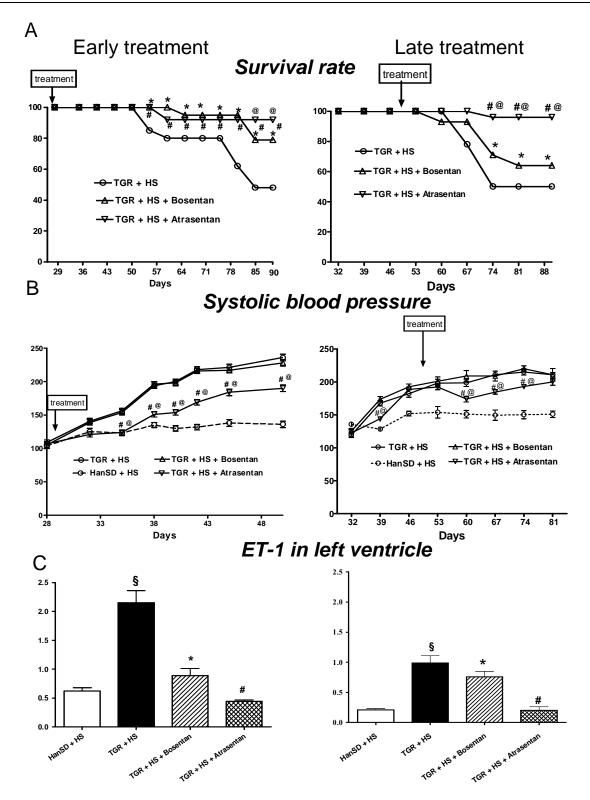

Fig. 2. Survival rate (A), systolic blood pressure (B) and ET-1 concentration in left ventricle (C) in homozygous Ren-2 transgenic rats. § untreated TGR vs control HanSD, * bosentan vs. untreated TGR, # atrasentan vs. untreated TGR, @ atrasentan vs. bosentan treated TGR.

When the treatment was begun after substantial hypertension had already developed (regression study) (Fig. 2, right panel), ("late treatment" started at the age of 51 days, ended at the age of 90 days), untreated homozygous animals showed a high mortality, podocyte

injury, thickening of GBM and proteinuria but not yet glomerulosclerosis (Opočenský et al. 2006). Although there was a temporary drop of blood pressure in ETA antagonist-treated rats, there was no difference in the hypertension between different treatment groups of S74 Vernerová et al. Vol. 58

animals at the end of experiment. Surprisingly, only selective blockade of the ET_A receptor but not combined ET_A/ET_B receptor blockade had striking effect on survival and elevated cardiac ET levels. Moreover, ET_A receptor blocker (atrasentan) almost normalized glomerular barrier and prevented or even reversed podocyte injury and proteinuria (Opočenský *et al.* 2006).

ET blockade in heterozygous TGR

Prevention study in heterozygous male TGR (Fig. 3, left panel) (Vaněčková *et al.* 2006) showed similar results as with homozygous animals. We confirmed that the treatment with either non-selective ET_A/ET_B or selective ET_A receptor blocker improved survival, cardiac hypertrophy, glomerulosclerosis and left ventricular ET-1 tissue concentration, whereas only ET_A receptor blockade reduced proteinuria and hypertension.

Regression study in heterozygous TGR (Fig. 3, right panel) also showed similar effect of ET receptor blockade. Similarly, in this experiment ET_A blockade was superior to ET_A/ET_B blockade. ET_A blockade improved not only biochemical parameters, blood pressure and proteinuria, but also almost restored podocyte structure and reversed podocyte phenotype changes represented by the expression of CD 10, desmin and vimentin (Vernerová *et al.* 2008).

It is difficult to explain small efficacy of ET_A/ET_B receptor blocker (bosentan) in heterozygous animals. We did not confirm our previous results (Opočenský *et al.* 2004) where bosentan markedly improved survival, proteinuria, glomerulosclerosis and cardiac hypertrophy, except for the fact that our last studies (Vaněčková *et al.* 2006, Vernerová *et al.* 2008) lasted only half the time of the previous one (90 vs. 180 days of age).

Role of salt

Dietary sodium plays an important role in the pathogenesis of hypertension not only in humans (Weinberger 1996) but also in salt-sensitive models of hypertension (Dahl *et al.* 1968, Opočenský *et al.* 2004). Ren-2 transgenic rats represent a model with a strong salt-dependent component. In our previous study (Vaněčková *et al.* 2006) HSD applied to young animals significantly accelerated the development of hypertension in heterozygous rats and worsened all measured parameters except for the blood pressure at the end of

experiment. We suppose that one reason for this could be that sudden onset of hypertension in animals on high-salt diet may cause severe organ damage in this time and this could lead to the worsening of renal parameters. Animals on normal salt diet, in which the BP rise is gradual, can probably better adapt to hypertension, which results in milder organ damage. Interestingly, we found great similarities (Vaněčková et al. 2006, Vernerová et al. 2008) when comparing our data from regression protocol of heterozygous TGR on high-salt diet with those obtained from TGR on normal salt diet. These results are in agreement with those of Chung et al. (1993), who also used old animals with established hypertension (aged 3-5 months). We suppose that the effect of salt component in regression model is attenuated. One explanation for this could be the fact that young animals are more susceptible to hypertensive injury (Zicha and Kuneš 1999). On the other hand, it should also be mentioned that in this type of experiment the increase in blood pressure is gradual and hypertensive acceleration due to high salt diet is attenuated.

Role of endothelin blockade

We found similar changes in male heterozygous as in male homozygous TGR with early-onset and lateonset ETA receptor blocker treatment, i.e. decline in blood pressure seen as early as one week after the beginning of the treatment, an almost identical survival and similar changes in proteinuria. On the other hand, cardiac and kidney hypertrophy were slightly greater together with higher tissue ET-1 concentrations in our study with the early-onset ET receptor blockade (Vaněčková et al. 2006), probably reflecting high dietary sodium exposure of these rats earlier in life, which causes marked acceleration of hypertension (Zicha and Kuneš 1999). We have repeatedly confirmed the efficacy of selective ETA receptor blockade over non-selective blockade in Ren-2 rats (Vaněčková et al. 2005, 2006), which is probably due to the fact that nonselective receptor blockers inhibit concomitantly not only vasoconstrictor ETA receptors but also ETB receptors mediating vasodilatation and natriuresis. The blood pressure lowering effect of ETA receptor blockers was shown in several other rat strains and was usually accompanied by antiproteinuric actions, which has been explained by the effect on preserving the integrity of podocytes. The exact mechanism(s) leading to the reduction of proteinuria by ETA receptor blockade are not known yet.

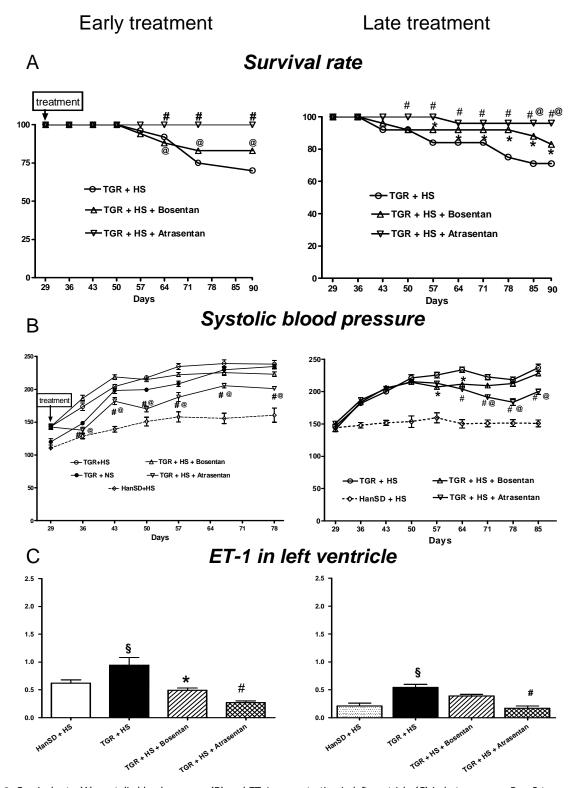

Fig. 3. Survival rate (A), systolic blood pressure (B) and ET-1 concentration in left ventricle (C) in heterozygous Ren-2 transgenic rats. § untreated TGR vs. control HanSD, * bosentan vs. untreated TGR, # atrasentan vs. untreated TGR, @ atrasentan vs.bosentan treated

Podocyte damage

Podocytes are terminally differentiated epithelial cells which serve several function including regulation of glomerular permselectivity (Tryggvason

Wartiowaara 2001), structural support for glomerular capillaries together with mesangial cells, remodeling of glomerular basement membrane (GBM) in cooperation with endothelial and mesangial cells (St John and Abrahamson 2001) and endocytosis of filtered proteins S76 Vernerová et al. Vol. 58

(Ina et al. 2002). Podocyte is a primary target of injury in many types of proteinuric glomerular diseases including diabetic nephropathy, membranous nephropathy, minimal change disease and FSGS. Podocytes are probably primarily or secondarily injured by mechanical forces resulting from glomerular capillary hypertension. Most of the morphological patterns of renal injury do not correspond to a single specific disease entity, i.e. different etiology might cause the same histological picture. Durvasula and Shankland (2005) showed that the resulting mechanical stress experienced by podocytes initiates a series of maladaptive response including impaired function, apoptosis and detachment. We found first podocyte impairment immunohistochemically even before the onset of ultrastructural changes (Vernerová et al. 2008). We confirmed results of Nagase (Nagase et al. 2006), who reported first immunological changes of podocyte in Dahl sensitive rats at the time, when proteinuria was only moderate. Ultrastructural changes followed three weeks later. Pugliese et al. (2007) showed the same results in Milan hypertensive strain where synaptopodin and nephrin expression were reduced without morphological or ultrastructural podocyte changes. We suppose that pathologic changes of podocytes and of GBM occur early in the course of some diseases connected with nephrotic syndrome (not only of diabetic nephropathy but also of hypertension) and may play an important role for albuminuria development.

Conclusions

Structural changes in men vary depending on the form and duration of hypertension. Accelerated (malignant) hypertension is usually preceded by a benign form, although it may arise de novo. In accelerated phase of hypertension, glomerular changes are more severe in men. Usually, at least one-third of glomeruli disclose fibrinoid necrosis of their capillaries, mesangium and associated afferent arteriole. Chronic changes in malignant hypertension found in Ren-2 TGR model are

mostly those seen in benign hypertension, in that there is a collapse of the capillary tuft with wrinkling of the GBM. Second type of the collapse (almost acellular collagenized glomeruli) was found only sporadically.

Two basic types of glomerulosclerosis are seen in benign hypertension, the first is ischemic, classical lesion associated with the collapse of capillary loops. The second type of glomerular lesion corresponds to FSGS. It is similar to the primary FSGS associated with nephrotic syndrome, as well as multiple secondary forms. These lesions are similar in both species.

Emerging data from human biopsy samples and animal models suggest that podocyte injury following various insults (irrespective whether primary or secondary) causes similar morphologic features. Summarizing our results in Ren-2 TGR animals we propose the following sequence of morphological changes of podocytes:

- 1) Adaptive changes of podocytes with normal glomerular pattern in the light microscope, focal segmental foot processes fusion ultrastructurally. Only histochemical changes are present due to the impairment of proteins of filtration barrier and cytoskeleton.
- 2) Phenotypic changes of podocytes: the injury is reflected in altered cell morphology due to the diffuse fusion of foot processes and regressive changes of cytoplasm. These changes are obvious on the ultrastructural level.
- 3) Depletion of podocytes: injured podocytes detach from the underlying GBM and die.
- 4) Podocyte death is followed by synechia formation and accumulation of extracellular matrix, which corresponds to focal segmental glomerulosclerosis.

Conflict of Interest

There is no conflict of interest.

Acknowledgements

This study was supported by grant no. 305/07/J004 awarded to I.V. by the Czech Science Foundation.

References

CALLAHAN MF, LI P, FERRARIO CM, GANTEN D, MORRIS M: Salt-sensitive hypertension in (mREN-2)27 transgenic rats. *Hypertension* 27: 573-577, 1996.

CHUNG O, SCHIPS T, ROHMEISS P, GRETZ N, STRAUCH M, UNGER T: Protein excretion and renal adaptation of transgenic mRen2 rats to changing oral sodium loads. *J Hypertens* 11 (Suppl 5): S188-S189, 1993.

DAHL LK, KNUDSEN KD, HEINE MA, LEITL GJ: Effects of chronic excess salt ingestion. Modification of experimental hypertension in the rat by variations in the diet. *Circ Res* 22: 11-18, 1968.

- DURVASULA RV, SHANKLAND SJ: Mechanical strain increases SPARC levels in podocytes: implications for glomerulosclerosis. Am J Physiol 289: F577-F584, 2005.
- DVOŘÁK P, KRAMER HJ, BÄCKER A, MALÝ J, KOPKAN L, VANĚČKOVÁ I, VERNEROVÁ Z, OPOČENSKÝ M, TESAŘ V, BADER M, GANTEN D, JANDA J, ČERVENKA L: Blockade of endothelin receptors attenuates end-organ damage in homozygous hypertensive ren-2 transgenic rats. Kidney Blood Press Res 27: 248-258, 2004.
- FERRARI P, BARBER BR, TORIELLI L, FERRANDI M, SALARDI S, BIANCHI G: The Milan hypertensive rat as a model for studying cation transport abnormality in genetic hypertension. *Hypertension* **10**: 132-136, 1987.
- FLOEGE J, ALPERS CE, BURNS MW, PRITZL P, GORDON K, COUSER WG, JOHNSON RJ: Glomerular cells, extracellular matrix accumulation, and the development of glomerulosclerosis in the remnant kidney model. Lab Invest 66: 485-497, 1992.
- GOMEZ-SANCHEZ EP, ZHOU M, GOMEZ-SANCHEZ CE: Mineralocorticoids, salt and high blood pressure. Steroids 61: 184-188, 1996.
- INA K, KITAMURA H, TATSUKAWA S, TAKAYAMA T, FUJIKURA Y: Glomerular podocyte endocytosis of the diabetic rat. J Electron Microsc (Tokyo) 51: 275-279, 2002.
- JACINTO SM, MULLINS JJ, MITCHEL KD: Enhanced renal vascular responsiveness to angiotensin II in hypertensive ren-2 transgenic rats. Am J Physiol 276: F315-F322, 1999.
- KASHGARIAN M, STERZEL RB: The pathobiology of the mesangium. Kidney Int 41: 524-529, 1992.
- KOLETSKY S, PAVLICKO KM, RIVERA VELEZ JM: Renin angiotensin activity in hypertensive rats with a single ischemic kidney. Lab Invest 24: 41-44, 1971.
- LANGHEINRICH M, LEE MA, BÖHM M, PINTO YM, GANTEN D, PAUL M: The hypertensive Ren-2 transgenic rat TGR (mRen 2)27 in hypertension research. Characteristics and functional aspects. Am J Hypertens 9: 506-512, 1996.
- LANTELME P, MING LO, LUTTENAUER L, SASSARD J: Pivotal role of the renin-angiotensin system in Lyon hypertensive rats. Am J Physiol 273: R1793-R1799, 1997.
- MENEELY GR, BALL COT: Experimental epidemiology of chronic sodium chloride toxicity and the protective effect of potassium chloride. Am J Med 25: 713, 1958.
- MULLINS JJ, PETERS J, GANTEN D: Fulminant hypertension in transgenic rats harbouring the mouse Ren-2 gene. Nature (Lond) 344: 541-544, 1990.
- NAGASE M, SHIBATA S, YOSHIDA S, NAGASE T, GOTODA T, FUJITA T: Podocyte injury underlies the glomerulopathy of Dahl salt-hypertensive rats and is reversed by aldosterone blocker. Hypertension 47: 1084-1093, 2006.
- OKAMOTO AK: Development of a strain of spontaneously hypertensive rat. Jpn Circ J 27: 282-293, 1963.
- OPOČENSKÝ M, DVOŘÁK P, MALÝ J, KRAMER HJ, BÄCKER A, KOPKAN L, VERNEROVÁ Z, TESAŘ V, ZIMA T, BADER M, GANTEN D, JANDA J, VANĚČKOVÁ I: Chronic endothelin receptor blockade reduces end-organ damage independently of blood pressure effects in salt-loaded heterozygous Ren-2 transgenic rats. Physiol Res 53: 581-593, 2004.
- OPOČENSKÝ M, KRAMER HJ, BÄCKER A, VERNEROVÁ Z, EIS V, ČERVENKA L, ČERTÍKOVÁ-CHÁBOVÁ V, TESAŘ V, VANĚČKOVÁ I: Late-onset endothelin-A receptor blockade reduces podocyte injury in homozygous Ren-2 rats despite severe hypertension. Hypertension 48: 965-971, 2006.
- PAVENSTÄDT H, KRIZ W, KRETZLER M: Cell biology of the glomerular podocyte. Physiol Rev 83: 253-307, 2002.
- PINTO YM, PAUL M, GANTEN D: Lessons from rat models of hypertension: from Goldblatt to genetic engineering. Cardiovasc Res 39: 77-88, 1998.
- PUGLIESE G, RICCI C, IACOBINI C, MENINI S, FIORETTO P, FERRANDI M, GIARDINO LA, ARMELLONI S, MATTINZOLI D, RASTALDI MP, PUGLIESE F: Glomerular barrier dysfunction in glomerulosclerosisresistant Milan rats with experimental diabetes: the role of renal haemodynamics. J Pathol 213: 210-218, 2007.
- ROUX S, BREU V, ERTEL SI, CLOZEL M: Endotelin antagonism with bosentan: a review of potential applications. J Mol Med 77: 364-376, 1999.
- ST JOHN PL, ABRAHAMSON DR: Glomerular endothelial cells and podocytes jointly synthesize laminin-1 and -11 chains. Kidney Int 60: 1037-1046, 2001.

S78 Vernerová et al. Vol. 58

STRUTZ F, CARON P, TOMASZEWSKI I, FUMO P, ZIYADEH F, NEILSON EG: Transdifferentiation: a new concept in renal fibrogenesis. *J Am Soc Nephrol* **5**: 819, 1994.

- TRYGGVASON K, WARTIOWAARA J: Molecular basis of glomerular permselectivity. *Curr Opin Nephrol Hypertens* **10**: 543-549, 2001.
- VANĚČKOVÁ I, KRAMER H, BÄCKER A, VERNEROVÁ Z, OPOČENSKÝ M, ČERVENKA L: Early endothelin-A receptor blockade decreases blood pressure and ameliorates end-organ damage in homozygous Ren-2 rats. Hypertension 46: 969-974, 2005.
- VANĚČKOVÁ I, KRAMER HJ, BÄCKER A, SCHEJBALOVÁ S, VERNEROVÁ Z, EIS V, OPOČENSKÝ M, DVOŘÁK P, ČERVENKA L: Early-onset endothelin receptor blockade in hypertensive heterozygous Ren-2 rats. *Vascul Pharmacol* **45**: 163-170, 2006.
- VERNEROVÁ Z, KRAMER HJ, BÄCKER A, ČERVENKA L, OPOČENSKÝ M, HUSKOVÁ Z, VAŇOURKOVÁ Z, EIS V, ČERTÍKOVÁ-CHÁBOVÁ V, TESAŘ V, MALÝ J, VANĚČKOVÁ I: Endothelin receptor blockade in hypertensive heterozygous Ren-2 transgenic rats. *Vascul Pharmacol***48**: 165-73, 2008.
- VONGWIWATANA A, TASANARONG A, RAYNER DC, MELK A, HALLORAN PF: Epithelial to mesenchymal transition during late deterioration of human kidney transplants: the role of tubular cells in fibrogenesis. *Am J Transplant* 5: 1367-1374, 2005.
- WEINBERGER MH: Salt sensitivity: does it play an important role in the pathogenesis and treatment of hypertension? *Curr Opin Nephrol Hypertens* **5**: 205-208, 1996.
- WHITWORTH CE, VENIANT MM, FIRTH JD, CUMMING AD, MULLINS JJ: Endothelin in the kidney in malignant phase hypertension. *Hypertension* 26: 925-931, 1995.
- YANAGISAWA M, KURIHARA H, KIMURA S, TOMOBE Y, KOBAYASHI M, MITSUI Y, YAZAKI Y, GOTO K, MASAKI T: A novel potent vasoconstrictor peptide produced by vascular endothelial cells. *Nature* **332**: 411-415, 1988.
- ZICHA J, KUNEŠ J: Ontogenetic aspects of hypertension development: analysis in the rat. *Physiol Rev* **79**: 1227-1282, 1999.